

Hepatitis C virus and autoimmunity

Barbara C. Böckle · Norbert T. Sepp

Received: 15 February 2010 / Accepted: 04 March 2010
© Springer-Verlag 2010

Abstract Hepatitis C virus infection is associated with several extrahepatic manifestations. About 60% of patients infected with HCV develop at least one extrahepatic manifestation. The majority of these diseases seem to be triggered through autoimmune mechanisms, such as autoantibody production, autoreactive T cells and complex autoimmune mechanisms leading to systemic autoimmune disorders. In this review we categorize these diseases into three groups according to the main pathogenetic process involved, in particular B-cell-mediated, T-cell-mediated and complex autoimmune systemic diseases.

Keywords Hepatitis C · Extrahepatic manifestations · Autoimmune mechanism · Mixed cryoglobulinaemia vasculitis · Lymphoma

Introduction

Hepatitis C virus (HCV), a RNA virus, is a member of the Flaviviridae family. More than 170 million individuals worldwide are still chronically infected by HCV [1]. The acute infection is infrequently diagnosed because the clinical course is initially often clinically silent. Therefore, in most cases (80%) HCV leads to a chronic infection, followed by chronic hepatitis and some degree of fibrosis. The risk of aggravation and the development of cirrhosis are estimated at about 20% of affected patients. Severe complications and death are related to decompensation of cirrhosis, end-stage liver disease and hepatocellular carcinoma [2].

According to different studies, 40–80% of HCV-positive patients develop at least one extrahepatic manifestation (EHM) during the course of the disease, which is often the first and only clinical sign of chronic HCV infection [3]. Therefore, knowledge of EHM is also an important tool in the diagnosis of HCV infection.

Today, there has been growing interest in the pathogenetic role of chronic HCV infection leading to circulating autoantibodies, lymphoproliferative processes and autoimmune disease.

Pathogenesis of extrahepatic manifestations

The exact mechanism linking HCV infection with autoimmunity and lymphoproliferation is unknown. Moreover, sometimes it is not possible to define whether these EHMs represent true manifestations of HCV infection or if they are a consequence of the therapeutic regimen. Antiviral treatment with interferon-alpha (IFN- α) and subsequent clearing of HCV, for example, leads to

B.C. Böckle (✉) · N.T. Sepp
Department of Dermatology, Innsbruck Medical University,
Anichstrasse 35, A-6020 Innsbruck, Austria
Tel.: +43-512-50422966
Fax: +43-512-50423033
e-mail: barbara.boeckle@i-med.ac.at

improvement in vasculitic symptoms. Otherwise, vasculitis may also be exacerbated and even cases of new onset of vasculitis and systemic lupus erythematosus (SLE) have been reported [4, 5].

Genetic susceptibility, toxicity and other environmental factors may play a role in the induction of autoimmunity by HCV (for example, concerning the prevalence of lymphomas, it is evident that a clear south–north gradient exists in part reflecting different HCV infection prevalence in the general population, therefore suggesting the contribution of environmental and/or genetic factors [6, 7]). These factors influence the ability of the host to clear the virus or sustain humoral or cell-mediated immune responses and trigger autoimmunity [8].

The development of autoimmune processes in patients with chronic HCV infection is intriguing as it may suggest an additional extrahepatic reservoir of HCV replication, as well as potential mechanisms by which viruses can trigger autoimmunity in general. Two main theories have been proposed for the induction of autoimmunity by viral agents [9]: (1) the molecular mimicry theory suggests that sequence similarities between viral proteins and self proteins can induce a crossover immune response to self antigens; and (2) the bystander activation theory proposes that viral infection of a certain tissue can induce local inflammation (e.g. by cytokine release), resulting in activation of autoreactive T-cells that were dormant or suppressed by peripheral regulatory mechanisms [10]. It has been speculated that HCV infection could initiate autoimmune processes through both mechanisms [11, 12].

The infected extrahepatic tissues, especially circulating blood cells, might act as a reservoir for HCV and play a role in both HCV persistence and reactivation of infection [13]. The specific tropism of HCV for circulating blood cells, in particular lymphotropism, provides a link between HCV and the development of autoimmune and neoplastic haematological processes [14].

Several components of the immune system have been investigated, leading to the suspicion of a global immune dysregulation during HCV infection [15]. The following components of the immune system are responsible for the expansion of autoimmunity in chronic HCV infection and include T cells and B cells.

T cells

CD4⁺/CD25⁺ regulatory T cells seem to be defective in untreated HCV-positive patients with mixed cryoglobulinaemia (MC) compared to asymptomatic MC carriers, MC-negative subjects or healthy controls [16]. Dominant T-cell suppression of B cells producing autoantibodies

seems to be attenuated. An autoreactive T-cell response may be responsible for endocrine disorders in chronic HCV infection [17]. According to Akeno et al. [12], CD81 receptors are expressed on thyroid cells which are able to bind HCV envelope glycoprotein E2. This binding induces several signalling cascades and leads to IL-8 release. In summary, the authors suggested that the association between HCV infection and thyroid autoimmunity is due to HCV infection of the thyroid resulting in release of proinflammatory mediators such as IL-8, and induction of thyroid autoimmunity by bystander activation mechanisms.

B cells

A nonspecific activation of the immune system triggered by HCV infection seems to be responsible for the production of autoantibodies directed towards non-strictly hepatic antigens, for example non-organ-specific autoantibodies (NOSA), rheumatoid factor (RF), etc. [15]. Additionally, the phenomenon of molecular mimicry also seems to be responsible for the induction of NOSAs [11].

Several studies have focused on the importance of sustained antigenic stimulation. The specific binding between the HCV E2 protein and the CD81 molecule of B cells led to the hypothesis of a possible role played by HCV in the promotion of a continuous polyclonal B cell response to viral antigens which favour the development of lymphoproliferative disorders (LPDs) [18]. It has also been hypothesized that immune complexes of HCV bound to IgG stimulate RF-expressing B cells through the B cell receptor and act in concert with undefined accessory molecules [19].

The highest levels of B-lymphocyte stimulator (BAFF) have been found in chronic HCV-infected subjects with clinical and laboratory features of autoimmunity [20]. HCV itself seems to be able to stimulate B cells through different pathways and mechanisms and therefore reduces 100-fold the level of antigen receptor ligation required for B-cell activation [21]. Moreover, the binding of HCV to B cells may also favour viral persistence by inhibiting NK-mediated cytotoxicity and drive the immune response towards a Th2 profile that is associated with enhanced humoral immune responses and autoantibody production [22]. This may be linked with an enhanced humoral immune response and autoantibody production. Besides B-cell activation (non-antigen-specific and antigen-specific), HCV seems to infect B lymphocytes directly.

Aberrant RF⁺ B-cell lymphoproliferation represents the pathological trigger for MC [23]. The antigenic

dependence of these B cells is supported by evidence that HCV-associated MC and non-Hodgkin lymphoma (NHL) disappear after successful treatment of HCV infection.

As mentioned above, HCV infection may lead through a complex pathogenetic process to the development of LPDs. Usually after a long follow-up period patients with MC may develop lymphomas, and therefore MC is considered a borderline (benign/malignant) lymphoproliferative disease [24]. Additionally, an increased expression of bcl-2 protein, an inhibitor of apoptosis, has been observed in patients with HCV-associated MC and may be a consequence of t(14;18) translocation that occurs during early B-cell development. Hence, it has been speculated that an initial polyclonal lymphoproliferation may result in the emergence of a clone protected from apoptosis. A combination of genetic factors, environmental factors and HCV itself [13] results in additional muta-

tional events with activation of oncogenes (e.g. *myc* oncogenes) resulting in NHL [25–27].

Finally, we suggest that an interaction between the humoral and cellular immune systems triggers an autoimmune process and is therefore responsible for the development of systemic autoimmune diseases (SAD) during HCV infection. In Fig. 1 these considerations are summarized (referring to Ferri et al. [8]). According to these considerations HCV-associated autoimmune-derived EHM can be divided into mainly B-cell-mediated, T-cell-mediated and complex (T- and B-cell-mediated) autoimmune diseases.

B-cell-triggered autoimmune diseases during HCV infection

HCV-associated MC cryoglobulinaemia

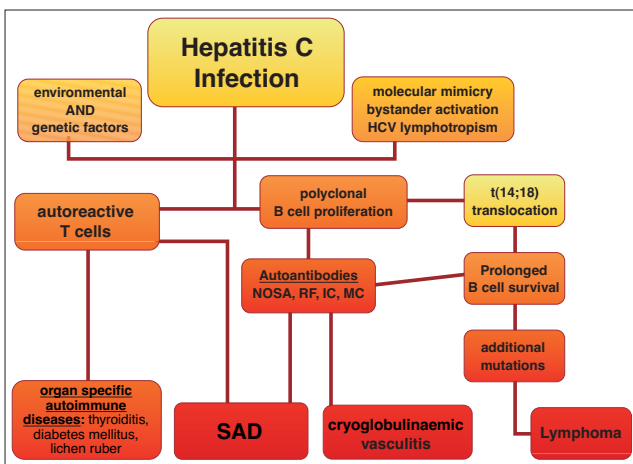

Fig. 1 Pathogenesis of extrahepatic manifestations in chronic hepatitis C infection (according to Ferri [8]) outlining the complex pathogenetic process of extrahepatic manifestations. Depending to the host (e.g. genetic factors) and unknown environmental factors, hepatitis C virus infection leads through several mechanisms (molecular mimicry, bystander activation and HCV lymphotropism) to the formation of autoreactive T cells and polyclonal B-cell proliferation. Autoreactive T cells and autoantibody formation cause cryoglobulinaemic vasculitis, organ-specific autoimmune diseases and systemic autoimmune diseases (SAD). In addition, continuous B-cell stimulation generates the development or rather selection of a B-cell clone (e.g. the t(14;18) translocation responsible for prolonged B-cell survival). Further genetic alterations (e.g. *myc* oncogenes) are responsible for the development of lymphomas

Cryoglobulins are defined by the presence of circulating immunoglobulins that precipitate as serum is cooled below core body temperature and redissolved when rewarmed. Cryoglobulins have been classified by Brouet et al. [28] (see Table 1). HCV is strongly associated with MC type II and III. Cryoprecipitates usually contain large amounts of HCV antigen and/or antibodies against HCV [29].

Although more than 50% of patients with chronic HCV infection have circulating serum cryoglobulins (cryoglobulinaemia), the majority (90%) have no clinical symptoms and need no specific therapy for cryoglobulinaemia. MC develops in only 5–10% of these HCV-infected patients [30]. It is not known why HCV induces the production of MC in some patients but not in others. This may indicate that other factors besides HCV infection are needed for the development of MC.

The term “mixed cryoglobulinaemia” is used when patients with cryoglobulinaemia have clinical manifestations. It is a systemic vasculitic disease that is characterized by the deposition of circulating immunocomplexes in small and medium-sized blood vessels and subsequent complement activation that results in clinical manifestations.

According to Sene et al. [31] cryoglobulinaemic vasculitis is associated with advanced age, longer duration

Table 1 Classification of cryoglobulins

Type	Clonality of immunoglobulins	Associated diseases	Prevalence (%)
I	Monoclonal immunoglobulins (IgM > IgG > IgA)	Lymphoproliferative disease	10–15
II (mixed)	Polyclonal immunoglobulins (mainly IgG) plus monoclonal immunoglobulins (IgG, IgM, IgA)	Mixed cryoglobulinemia; infections, autoimmune disorders, rarely essential	50–60
III (mixed)	Polyclonal immunoglobulins (mainly IgG) plus polyclonal immunoglobulins (IgG, IgM, IgA)	Mixed cryoglobulinemia; infections, autoimmune disorders, rarely essential	30–40

of HCV infection, type II MHC and a higher MC serum level. Serum mixed cryoglobulins can be found in asymptomatic chronically HCV-infected individuals; this condition may be present for years before clinical onset of the disease [32].

MC syndrome is characterized by a typical clinical triad: purpura, weakness, arthralgia [33]; the most frequent target organs are skin, joints, nerves and kidneys.

Skin

More than 90% of patients with symptomatic HCV-associated MC develop palpable purpura, primarily of the lower legs. It is frequently intermittent, and is often the initial manifestation of HCV-associated MC. Histology typically reveals a leucocytoclastic vasculitis, with deposition of IgM RF, IgG, C3 and neutrophils in the vessel wall [34]. Laboratory investigation often reveals high RF titres, which is frequently the initial sign of HCV-induced MC. These purpuric lesions may occasionally progress to chronic and/or large ulcerations. Raynaud's syndrome and acrocyanosis, which evolve to digital ulcers, can also occur [35]. Besides vasculitis, various co-factors contribute to the development of cutaneous manifestations (orthostatic purpura and ulcers), in particular chronic venous insufficiency, physical stress, prolonged standing and haemorrhological disturbances [36]. Patients with HIV coinfection who present to the HIV unit in our department have a considerably lower prevalence of vasculitis than those with HCV mono-infection. Interestingly, in accordance with our clinical observations, Ramos-Casals et al. have found that HCV and HIV coinfection significantly attenuates the clinical and immunological expression of cryoglobulinaemia, except in coinfecting patients with high viral loads of the two viruses [37].

Renal involvement

HCV-associated MC renal involvement is reported in one-third of these patients and usually appears as a type I membranoproliferative glomerulonephritis [30]. It frequently predicts a poor clinical course. Manifestations range from isolated proteinuria to nephritic syndrome with variable progression towards chronic renal insufficiency.

Arthralgia

Patients with MC frequently complain about arthralgia, whereas clinical signs of arthritis are relatively rare.

According to Fadda et al., MC-positive arthritis is consistently nonerosive, asymmetrical and pauciarticular [38].

Neuropathy

The incidence of neurological involvement is variable and can be as high as 55% [39]. Sensorimotor neuropathy may arise from the deposition of cryoprecipitable immune complexes in the vasa vasorum or rather from a vasculitis of the vasa vasorum. Additionally, a significant association between anti-GM1 and antisuiphatide antibodies and the involvement of the peripheral nervous system has been observed in HCV-associated MC. Antineuronal reactivity may also be a direct trigger of neurological injury in this disorder [40]. The most frequently described form is a distal mild sensory neuritis [41, 42]. It is characterized by numbness, burning, pins and needles, skin crawling and itching that occurs most often on the hands and feet with nocturnal exacerbation. Bilateral, more often asymmetrical, polyneuropathies represent 45–70% of the MC polyneuropathies and mononeuritis multiplex 30–55% [43]. A few months to a few years after sensory symptoms, motor deficits may appear and affect the lower limbs. Painful paraesthesias and concomitant weakness, particularly in the lower limbs may abruptly occur [44], as may isolated mononeuritis, manifested by foot or wrist drop. Therapy with IFN- α can worsen MC-related polyneuropathy [45]. The involvement of the central nervous system is unusual and presents as transient dysarthria and hemiplegia [46, 47].

Xerostomia and xerophthalmia

Xerostomia and xerophthalmia is frequently observed in MC-positive patients, whereas only a few meet the classification criteria for a primary Sjögren syndrome (SS, see below).

Liver

The association between MC and severe liver damage has been discussed. According to Kayali et al., there is a highly significant association between cirrhosis and cryoglobulinaemia [48].

Endocrinological manifestations

Thyroid disorders, diabetes mellitus and erectile dysfunction [49, 50] are more frequent in HCV-positive

patients with and without MC syndrome than in the general population (see below).

Interstitial lung fibrosis

Interstitial lung fibrosis has been rarely reported in HCV-positive patients with or without MC [51].

Widespread vasculitis

This is a vasculitis with multiple organ involvement that affects only a small proportion of MC patients [52]. This severe complication involves the skin, kidneys, lungs, central nervous system and gastrointestinal tract. Sometimes intestinal vasculitis simulating an acute abdomen may suddenly complicate the disease. Immediate diagnosis of this life-threatening complication and subsequent immunosuppressive treatment are required.

The history and prognosis of MC syndrome are variable and highly dependent on renal involvement [8, 53].

Diagnosis

No standardized criteria are presently available for the diagnosis of MC syndrome. However, useful classifications according to Ferri et al. have been proposed [8, 54].

Laboratory investigations have revealed mixed cryoglobulins, low C4, normal C3, depressed total haemolytic complement levels, monoclonal proteinemia or RF activity. In general, the level of cryoglobulins is not correlated with the severity of the disease [42]. Interestingly, a sudden decrease or sudden lack of cryoglobulins with or without abnormally high levels of C4 may be a signal of an ongoing lymphoma [55].

As mentioned above, MC syndrome is a borderline disease between autoimmune diseases and malignancies. Careful patient evaluation is necessary for a correct diagnosis of MC syndrome in order to differentiate it from other systemic autoimmune disorders. Moreover, an exact diagnosis of MC syndrome is required in order to prevent the development of malignancies through early clinical monitoring [8].

Therapy

According to the developmental stage of the disease (1. HCV infection, 2. LPD, and 3. MC) the treatment options vary. It can be treated with an aetiological, pathogenetic and/or symptomatic approach [8].

Pegylated IFN- α (Peg-IFN- α) and ribavirin therapy for HCV-associated MC is now established [56, 57]. The therapy has to eradicate the virus since treating the clinical manifestation leads only to a temporary control of the disease. Interestingly, studies have revealed that clinicoimmunological and virological response are generally strictly related [58]. It is suggested that IFN treatment, when successful, is able to help in preventing the evolution of HCV-associated MC LPDs [59]. In addition, a positive antiviral response is significantly related to the lack of detection of circulating B-cell clones with t(14;18) translocation, the basis for possible LPDs [53]. Nevertheless, antiviral therapy of MC syndrome is more complex for several reasons including the absence of standardized treatment protocols, the higher frequency of relapse and generic or MC syndrome-specific contraindications to antiviral treatment (e.g. acute nephritis, widespread vasculitis).

In patients in whom antiviral treatment is contraindicated or not tolerated or who are nonresponders, alternatives have to be used. These include corticosteroids, immunosuppressive drugs (azathioprine, cyclophosphamide), plasmapheresis and a hypoantigenic diet [53].

Several studies have shown that rituximab, a chimeric antibody against the CD20 B-cell-specific surface antigen, is effective in most patients with MC, leading to improvement or resolution of the syndrome and also to regression of the expanded B-cell clones [60]. However, this drug leads to an increase in HCV replication. Therefore, combination therapy with rituximab and Peg-IFN- α plus ribavirin appears logical and may target both the viral trigger and the downstream B-cell arm of autoimmunity [61]. Summarizing, the specific treatment should be individually tailored.

Lymphoma

HCV-associated lymphatic malignancies may be observed during the course of MC [62, 63] or they may be independent forms in patients without MC [64]. The association between NHL and HCV infection has been examined in many retrospective case-control studies [7, 65, 66]. According to Monti et al. [67] patients with MC have a 35 times higher risk of NHL than the general population. Whether HCV is associated with an increased risk for all NHL subtypes or only certain subtypes is an important unresolved question. Generally, low-grade lymphomas are more frequently associated with HCV than high-grade lymphomas. The most common HCV-related lymphatic malignancy is B-cell-derived NHL [68]. More than half of those with HCV-related NHL show extranodal involvement (particularly the salivary

glands and liver) compared with only 19% of those with non-HCV-related lymphomas [69]. Among HCV-infected patients with splenic marginal zone NHL, treatment of infection with IFN- α -based regimens can lead to HCV clearance and, simultaneously, regression of NHL [70]. The diagnosis may be missed over a long period due to the occult presentation and/or the similarity to chronic HCV infection.

In light of the treatment options for MC syndrome (see above), the inclusion of antiviral therapy seems to be rational in therapeutic schemes for HCV-positive NHL. Although antiviral therapy (Peg-IFN- α and ribavirin) appears to be an attractive therapeutic tool for low-grade HCV-positive NHL [71], in intermediate and high-grade NHL, chemotherapy would be expected to be necessary and antiviral treatment may be suggested as maintenance therapy after completion of chemotherapy [72]. The use of rituximab in HCV-associated NHL, in monotherapy or in combination with antiviral treatment and/or chemotherapy appears very promising, especially in the setting of low-grade NHL, where rituximab monotherapy has been proposed as first-line treatment [73].

Autoantibodies associated with chronic HCV infection

Circulating autoantibodies, including antinuclear antibodies (ANA), RF, antiphospholipid (aPL) antibodies, cryoglobulins, anti-smooth muscle actin (SMA) antibodies, liver-kidney microsomal antibodies (LKM), and anti-thyroid peroxidase, are often detected in patients with chronic HCV infection [3, 74, 75]. ANA, RF and SMA are the most common. Other autoantibodies, for example anti-dsDNA, anti-extractable nuclear antigen antibody, anti-mitochondrial antibodies and anti-LKM, are infrequent. The autoantibody titres are low; there is no female predominance and no correlation with specific HLA-DR genes [23]. NOSA positivity seems to be associated with a more severe liver disease and a more advanced stage of liver fibrosis [76].

Gatselis et al. [74] found a negative correlation between the efficacy of antiviral treatment for HCV and the presence of ANA and SMA before treatment and their increase during therapy. A highly favourable treatment response was associated with an absence of ANA and a decrease in SMA titres during therapy. On the other hand, Stroffolini et al. [77] found no correlation between NOSAs and the main HCV features or the response to antiviral treatment. These autoantibodies are usually detected in the course of other autoimmune disease which is why the very same should be considered in the differential diagnosis. The presence of autoantibodies does not itself represent a contraindication to IFN-based treatment [15].

T-cell-triggered autoimmune diseases during HCV infection

Autoimmune thyroid disease

HCV infection is associated with a high prevalence of thyroid autoantibodies, but only a proportion of these patients also show thyroid dysfunction [78].

A striking association in autoimmune thyroid disease in the setting of HCV infection has emerged during IFN- α treatment. IFN- α is able to induce thyroid autoantibodies in HCV-infected individuals and precipitates thyroid dysfunction in patients with existing autoantibodies. Antiviral therapy is contraindicated in patients with thyroid disease not controlled by hormone therapy. The presence of autoantibodies without clinical manifestations is a relative contraindication to antiviral therapy. Antiviral therapy can be continued if there is good therapeutic control of preexisting thyroid disease [79].

Diabetes mellitus

The prevalence of type 2 diabetes is higher in patients with HCV-associated MC than in the general population [80]. Metabolic disorders in HCV-infected patients may be related to the development of steatosis or cirrhosis, whose clinical significance in HCV-infected patients has recently been emphasized [81]. However, cirrhosis alone seems not to explain the epidemiological link between HCV and diabetes mellitus. HCV may independently contribute to the development of diabetes. A high insulin resistance has been found in patients with chronic HCV infection [80, 82]. The role of HCV therapy and its effect on diabetes is a matter of debate. IFN- α therapy may induce insulin-dependent diabetes by stimulating an autoimmune process against pancreatic beta cells [83]. On the other hand, it has been suggested that IFN- α treatment might improve glucose intolerance in HCV-infected patients and therefore may be beneficial [84, 85].

Dermatological disorders

Dermatological diseases associated with chronic HCV infection include cryoglobulinaemic vasculitis (see above), porphyria cutanea tarda and lichen planus (LP). A strong association, about 50%, between sporadic porphyria cutanea tarda and HCV infection has been revealed [86, 87]. However, the pathogenetic mechanisms are unclear and an autoimmune pathogenetic pathway is unlikely. Other diseases, such as pyoderma gan-

grenosum, chronic urticaria, panarteritis nodosa, erythema nodosum, erythema multiforme, malacoplakia, pemphigus vulgaris, Behçet's disease and pruritus have been reported anecdotally and described only in a few case reports [86, 88, 89].

Lichen planus and oral lichen planus

Epidemiological data suggest a relationship between LP and chronic HCV infection [90, 91]. The aetiology of LP and oral LP (OLP) remains unclear. Skin biopsy typically shows a lymphocytic infiltrate in the upper dermis. The mechanism of epithelial cell destruction by cytotoxic T cells is speculated to be involved in the aetiology of LP and OLP.

HCV RNA has been found in LP lesional tissue using *in situ* hybridization and PCR techniques. HCV is unlikely to cause direct damage to epithelial cells since it is also found in normal mucosa. Moreover, HCV-specific T cells have been found in the oral mucosa of patients with HCV infection and LP. Therefore, it is speculated that HCV is implicated in the pathogenesis of LP. In OLP the oral cell damage is the result of direct immune aggression of epithelial cells expressing HCV antigens, or neoantigens expressed on epithelial cells infected with HCV could lead to this lichenoid inflammation [92].

Treatment with IFN- α with or without ribavirin has shown conflicting results: both improvement [86] and exacerbation of symptoms [93] have been reported.

Myocardial impairments

Hypertrophic dilated cardiomyopathy, arrhythmogenic right ventricular dysplasia cardiomyopathy and chronic myocarditis have recently been associated with chronic HCV infection. According to Sanchez and Bergasa there is a multifactorial pathway responsible for HCV-induced cardiomyopathy, including direct damage to the myocardium by HCV, autoimmunity, and programmed cell death in genetically susceptible patients [94].

The perception of cardiomyopathy as an EHM of HCV infection is of great importance because the treatments available for chronic HCV at present are considered relative contraindications in patients with myocardial dysfunction. However, if causative and pathophysiological mechanisms underlying HCV-associated cardiomyopathy are further elucidated and if the myocardial damage is indeed caused by HCV, these patients would benefit from therapeutic interventions (IFN- α and ribavirin) that may result in eradication of the virus and reversal of myocardial dysfunction [95].

Idiopathic pulmonary fibrosis

Studies have demonstrated a higher frequency of HCV in patients with idiopathic pulmonary fibrosis rather than in controls [96]. Kubo et al. suggested that activated T lymphocytes and eosinophils are related to the pathogenesis of idiopathic pulmonary fibrosis associated with HCV infection [97]. Other studies disagree regarding this relationship. In these studies the prevalence of anti-HCV antibodies does not differ from that in other lung diseases [98, 99]. Moreover, idiopathic interstitial pneumonitis seems to be an adverse reaction to IFN- α therapy in patients with chronic HCV infection [100].

Systemic autoimmune diseases during HCV infection

Several EHMs in patients with chronic HCV infection may lead to the fulfilment of the current classification criteria for some SAD. A high degree of association between HCV infection and SS, SLE and rheumatoid arthritis (RA) has been described. The main differential aspect between primary and HCV-associated SAD is the dominance of cryoglobulinaemia-related markers (cryoglobulins, RF, hypocomplementaemia) over specific SAD-related markers (anti-extractable nuclear antigen antibody, anti-dsDNA, anticyclic citrullinated peptide) in patients with HCV [75].

Sjögren's syndrome

Recent data suggest a close association between HCV and SS [101]. In most cases HCV-associated SS is indistinguishable from the primary form in accordance with the classification criteria. Hence, MC syndrome and SS share some symptoms: xerostomia and/or xerophthalmia, arthralgia, purpura, RF, serum cryoglobulins and B-cell lymphoma as a possible complication [102]. However, chronic HCV infection should be considered an exclusion criterion for the classification of primary SS, because the virus may be implicated in the development of SS [103]. The main difference between HCV-associated MC SS and primary SS is the immunological profile, with a predominance of cryoglobulinaemia-related markers (MC, RF, hypocomplementaemia) over characteristic SS-associated markers (low anti-Ro/SS-A and low anti-La/SS-B autoantibodies) in HCV-associated SS. Clinically, the majority of these patients (90%) lack xerophthalmia and xerostomia, whereas arthritis, cutaneous vasculitis and neuropathy beyond alteration of liver function are more frequent. Although only a few of these patients have sicca symptoms, more than 75% have histological evidence or a test abnormality (Schirmer

test, sialometry) consistent with SS [102, 104]. SS related to HCV may evolve into a B-cell malignant lymphoma, especially in the presence of MC [105].

There is currently no treatment protocol or evidence-based therapy that shows the efficacy of IFN- α therapy in HCV-associated sialadenitis.

Rheumatoid arthritis

Arthritis and/or arthralgia frequently occur during the course of chronic HCV infection and can be seen either as part of the autoimmune process (e.g. associated with cryoglobulinaemia) or independently. HCV arthritis unrelated to cryoglobulinaemia is far less common but represents an independent entity.

Whether arthritis is specifically attributable to HCV infection or to the nonspecific result of a chronic inflammatory process is not clear. Various hypotheses regarding the pathogenic mechanisms have been proposed, e.g. the coexistence of arthritis and HCV. Some authors suggest that HCV is a trigger for the arthritis in genetically predisposed individuals or that HCV causes a distinct infectious arthritis.

Two subsets of articular involvement in the course of HCV infection have been identified: a polyarthritis involving small joints that resembles RA and a nonerosive oligoarthritis often involving the medium-sized and large joints [38]. According to Rosner et al. [106] chronic inflammatory polyarthritis is the most frequent clinical presentation of HCV-related arthritis, and fulfils the American College of Rheumatology (ACR) criteria in more than 50% of patients. The existence of morning stiffness, rheumatoid nodules, erosive arthritis and anticyclic citrullinated peptide antibodies may be useful to diagnose a true coexistence of RA and HCV. Recent data suggest that anticyclic citrullinated peptide antibodies are useful in discriminating HCV patients with true RA from those with HCV-associated arthropathy [107, 108]. HCV infection should be considered in the differential diagnosis in patients with atypical arthritis. The therapeutic regimen is poorly standardized and treatment decisions should be taken on an individual basis. Mild non-erosive oligoarthritis [28, 90] is often sensitive to nonsteroidal antiinflammatory drugs, low doses of corticosteroids or hydroxychloroquine. Arthritis associated with cryoglobulinaemia usually responds to antiviral (Peg-IFN- α and ribavirin) treatment.

Systemic lupus erythematosus

Viruses have been suspected as potential aetiological or triggering agents in the pathogenesis of SLE [109].

Chronic HCV infection can induce clinical and serological features (arthritis, cytopenias, nephropathy, ANA or anti-dsDNA) which in combination may meet the ACR 1982 criteria for SLE. Therefore, it is suggested that HCV infection may mimic or coexist with SLE. Hence, patients with chronic HCV infection should be tested for the presence of ANA and anti-dsDNA. On the contrary, HCV testing should be considered in the diagnosis of SLE, especially in patients with low titres of autoantibodies, liver involvement, cryoglobulinaemia and the absence of skin manifestations [110, 111]. Aggravatingly, there are several reports of the development of SLE in patients receiving treatment with IFN- α for HCV infection [4, 112].

Autoimmune Cytopenias

Thrombocytopenia

Thrombocytopenia, defined as a platelet count of $<150,000/\mu\text{L}$, is commonly observed in patients with HCV infection and has a chronic clinical course. It is often believed to be due to cirrhosis, portal hypertension and hypersplenism, and among patients with cirrhosis and splenomegaly, patients with HCV infection seem to develop lower platelet counts than those with other causes of cirrhosis. However, the pathophysiology of thrombocytopenia is complex and multifactorial. Another contributing factor in the development of thrombocytopenia seems to be the bone marrow suppression caused by HCV itself or IFN- α treatment. Thrombocytopenia in patients with HCV infection shares many clinical features of idiopathic thrombocytopenic purpura [113, 114]. Several pathogenetic hypotheses exist. It is speculated that immune complexes of RF IgM and HCV-IgG antibodies in cryoglobulinaemia type II could bind to Fc receptors on platelets prompting their clearance. It has also been proposed that HCV binds to platelets and induces the development of neoantigens on the surface of the platelets, thereby contributing to autoantibody formation against target platelet glycoproteins. Furthermore, thrombopoietin deficiency secondary to liver dysfunction leads to thrombocytopenia [115].

HCV-associated autoimmune haemolytic anaemia

Coombs-positive autoimmune haemolytic anaemia can occur as an extrahepatic immunological abnormality in treatment-naïve patients with chronic HCV infection [116–118]. HCV-related autoimmune haemolytic anaemia seems frequently to be associated with autoim-

mune diseases, cryoglobulins and cirrhosis. However, treatment with IFN- α or ribavirin may also cause haemolytic anaemia and therefore has to be excluded as causal factor [119, 120].

Antiphospholipid syndrome

Investigators have frequently reported the occurrence of aPL antibodies in patients with chronic HCV infection [3, 75, 121, 122]. The clinical significance of aPL antibodies in patients with HCV infection is controversial. Harada et al. [123] have found that these antibodies are frequently present in HCV-infected patients but that they are not pathogenic. According to Ramos-Casals et al. [124], HCV-infected patients with aPL syndrome (APS) have a lower frequency of typical APS features (peripheral thrombosis, neurological features). The main APS-related features in HCV-infected patients are intraabdominal thrombotic events and myocardial infarction. Cojocaru et al. [125] investigated the prevalence of anticardiolipin antibodies in patients with asymptomatic chronic HCV infection-related acute ischaemic stroke. They found that patients with chronic HCV infection and related ischaemic stroke have a higher incidence of anticardiolipin antibodies. They suggest that it is clinically relevant if anticardiolipin antibodies are associated with HCV.

In summary, aPL antibodies are frequently found in patients with chronic HCV infection. Although most investigators claim that these antibodies are not pathogenic and therefore an epiphenomenon of the infection, a higher prevalence of thrombotic events has also been reported.

Autoimmune hepatitis

Autoimmune hepatitis (AIH) may also be associated with HCV infection [126]. Both, MC and AIH have mixed cryoglobulins. The differential diagnosis is difficult and causes a diagnostic challenge. MC syndrome is often presented with leucocytoclastic vasculitis, hypocomplementaemia and glomerulonephritis, whereas anti-SMA are more frequently seen in autoimmune hepatitis [8]. In turn, in many patients with AIH and hypergammaglobulinaemia, anti-HCV tests have turned out to be false-positive [127]. Accurate diagnosis is necessary (AIH or HCV with EHM) since treatments differ. Standard treatment of AIH is prednisolone alone or in combination with azathioprine [128]. Others have suggested that patients with combined features of HCV and AIH should undergo a course of corticosteroids to assess biochemical and histological response [129].

Dermatomyositis

There are few reports of the relationship between dermatomyositis and HCV infection. Several reports indicate that the immune response to HCV infection or HCV itself may be important in the pathogenesis of dermatomyositis in some patients [110, 130].

Other HCV-associated disorders

Mooren corneal ulcerations

Mooren corneal ulcerations are associated with HCV infection and cause pain, inflammation, tearing and loss of sight. IFN- α therapy leads to an improvement in these ulcers, which recur when the treatment is stopped [131]. The association is conflicting. According to Wang et al. [132], Mooren corneal ulcerations are not associated with HCV infection.

Osteosclerosis

Osteosclerosis, characterized by increased bone mass, has also been attributed to chronic HCV infection. Patients usually complain of painful extremities during the active phase of the disease [133].

Sarcoidosis

Sarcoidosis seems to be triggered by antiviral therapy (mainly IFN- α). Even treatment-naive HCV-infected patients develop sarcoidosis with mainly pulmonary involvement and also with cutaneous involvement. Sarcoidosis may initially manifest or be reactivated during or shortly after treatment with antiviral therapy in patients with chronic HCV infection [134, 135].

Conclusion

Evidence for HCV infection should always be sought in patients with nonspecific chronic fatigue, or rheumatic, haematological, endocrine and dermatological disorders.

Conflict of interest statement The authors declare that they have no conflict of interest related to the publication of this article.

Abbreviations

AIH autoimmune hepatitis
ANA antinuclear antibodies

APS antiphospholipid syndrome
 aPL antiphospholipid antibodies
 dsDNA double-stranded deoxyribonucleic acid
 EHM extrahepatic manifestations
 HCV hepatitis C virus
 HLA-DR human leukocyte antigen
 IFN- α interferon-alpha
 Peg-IFN- α pegylated interferon alpha
 LKM anti-liver kidney antibodies
 LP lichen planus
 LPD lymphoproliferative diseases
 MC mixed cryoglobulinaemia
 MHC major histocompatibility complex
 NHL non-Hodgkin lymphoma
 NOSA non-organ-specific autoantibodies
 OLP oral lichen planus
 RA rheumatoid arthritis
 SAD systemic autoimmune diseases
 SMA smooth muscle actin
 SS Sjögren's syndrome

References

- Perrault M, Pecheur EI (2009) The hepatitis C virus and its hepatic environment: a toxic but finely tuned partnership. *Biochem J* 423:303–314
- Lauer GM, Walker BD (2001) Hepatitis C virus infection. *N Engl J Med* 345:41–52
- Cacoub P, Renou C, Rosenthal E et al (2000) Extrahepatic manifestations associated with hepatitis C virus infection. A prospective multicenter study of 321 patients. The GERMIVIC. Groupe d'Etude et de Recherche en Medecine Interne et Maladies Infectieuses sur le Virus de l'Hepatitis C. *Medicine (Baltimore)* 79:47–56
- Niewold TB, Swedler WI (2005) Systemic lupus erythematosus arising during interferon-alpha therapy for cryoglobulinemic vasculitis associated with hepatitis C. *Clin Rheumatol* 24:178–181
- Beuthien W, Mellinshoff HU, Kempis J (2005) Vasculitic complications of interferon-alpha treatment for chronic hepatitis C virus infection: case report and review of the literature. *Clin Rheumatol* 24:507–515
- McCull MD, Singer IO, Tait RC et al (1997) The role of hepatitis C virus in the aetiology of non-Hodgkin's lymphoma – a regional association? *Leuk Lymphoma* 26:127–130
- Matsuo K, Kusano A, Sugumar A et al (2004) Effect of hepatitis C virus infection on the risk of non-Hodgkin's lymphoma: a meta-analysis of epidemiological studies. *Cancer Sci* 95:745–752
- Ferri C (2008) Mixed cryoglobulinemia. *Orphanet J Rare Dis* 3:25
- Benoist C, Mathis D (1998) Autoimmunity. The pathogen connection. *Nature* 394:227–228
- Fournie GJ, Mas M, Cautain B et al (2001) Induction of autoimmunity through bystander effects. Lessons from immunological disorders induced by heavy metals. *J Autoimmun* 16:319–326
- Gregorio GV, Choudhuri K, Ma Y et al (2003) Mimicry between the hepatitis C virus polyprotein and antigenic targets of nuclear and smooth muscle antibodies in chronic hepatitis C virus infection. *Clin Exp Immunol* 133:404–413
- Akeno N, Blackard JT, Tomer Y (2008) HCV E2 protein binds directly to thyroid cells and induces IL-8 production: a new mechanism for HCV induced thyroid autoimmunity. *J Autoimmun* 31:339–344
- Ferri C, Antonelli A, Mascia MT et al (2007) B-cells and mixed cryoglobulinemia. *Autoimmun Rev* 7:114–120
- Ducoulombier D, Roque-Afonso AM, Di Liberto G et al (2004) Frequent compartmentalization of hepatitis C virus variants in circulating B cells and monocytes. *Hepatology* 39:817–825
- Ferri S, Muratori L, Lenzi M et al (2008) HCV and autoimmunity. *Curr Pharm Des* 14:1678–1685
- Boyer O, Saadoun D, Abriol J et al (2004) CD4+CD25+ regulatory T-cell deficiency in patients with hepatitis C-mixed cryoglobulinemia vasculitis. *Blood* 103:3428–3430
- Antonelli A, Ferri C, Ferrari SM et al (2008) Immunopathogenesis of HCV-related endocrine manifestations in chronic hepatitis and mixed cryoglobulinemia. *Autoimmun Rev* 8:18–23
- Pileri P, Uematsu Y, Campagnoli S et al (1998) Binding of hepatitis C virus to CD81. *Science* 282:938–941
- Pena LR, Nand S, De Maria N et al (2000) Hepatitis C virus infection and lymphoproliferative disorders. *Dig Dis Sci* 45:1854–1860
- Toubi E, Gordon S, Kessel A et al (2006) Elevated serum B-lymphocyte activating factor (BAFF) in chronic hepatitis C virus infection: association with autoimmunity. *J Autoimmun* 27:134–139
- Carter RH, Fearon DT (1992) CD19: lowering the threshold for antigen receptor stimulation of B lymphocytes. *Science* 256:105–107
- Deng J, DeKruyff RH, Freeman GJ et al (2002) Critical role of CD81 in cognate T-B cell interactions leading to Th2 responses. *Int Immunol* 14:513–523
- Agnello V, De Rosa FG (2004) Extrahepatic disease manifestations of HCV infection: some current issues. *J Hepatol* 40:341–352
- Zignego AL, Brechot C (1999) Extrahepatic manifestations of HCV infection: facts and controversies. *J Hepatol* 31:369–376
- Zignego AL, Giannelli F, Marocchi ME et al (2000) T(14;18) translocation in chronic hepatitis C virus infection. *Hepatology* 31:474–479
- McDonnell TJ, Korsmeyer SJ (1991) Progression from lymphoid hyperplasia to high-grade malignant lymphoma in mice transgenic for the t(14;18). *Nature* 349:254–256
- Ellis M, Rathaus M, Amiel A et al (1995) Monoclonal lymphocyte proliferation and bcl-2 rearrangement in essential mixed cryoglobulinaemia. *Eur J Clin Invest* 25:833–837
- Brouet JC, Clauvel JP, Danon F et al (1974) Biologic and clinical significance of cryoglobulins. A report of 86 cases. *Am J Med* 57:775–788
- Misiani R, Bellavita P, Fenili D et al (1992) Hepatitis C virus infection in patients with essential mixed cryoglobulinemia. *Ann Intern Med* 117:573–577
- Saadoun D, Landau DA, Calabrese LH et al (2007) Hepatitis C-associated mixed cryoglobulinaemia: a crossroad between autoimmunity and lymphoproliferation. *Rheumatology (Oxford)* 46:1234–1242
- Sene D, Ghillani-Dalbin P, Thibault V et al (2004) Longterm course of mixed cryoglobulinemia in patients infected with hepatitis C virus. *J Rheumatol* 31:2199–2206
- Pawlotsky JM, Ben Yahia M, Andre C et al (1994) Immunological disorders in C virus chronic active hepatitis: a prospective case-control study. *Hepatology* 19:841–848
- Meltzer M, Franklin EC, Elias K et al (1966) Cryoglobulinemia – a clinical and laboratory study. II. Cryoglobulins with rheumatoid factor activity. *Am J Med* 40:837–856
- Sansonno D, Cornacchiulo V, Iacobelli AR et al (1995) Localization of hepatitis C virus antigens in liver and skin tissues of chronic hepatitis C virus-infected patients with mixed cryoglobulinemia. *Hepatology* 21:305–312

35. Sansonno D, Carbone A, De Re V et al (2007) Hepatitis C virus infection, cryoglobulinaemia, and beyond. *Rheumatology (Oxford)* 46:572–578
36. Ferri C, Mannini L, Bartoli V et al (1990) Blood viscosity and filtration abnormalities in mixed cryoglobulinemia patients. *Clin Exp Rheumatol* 8:271–281
37. Ramos-Casals M, Fornis X, Brito-Zeron P et al (2007) Cryoglobulinaemia associated with hepatitis C virus: influence of HCV genotypes, HCV-RNA viraemia and HIV coinfection. *J Viral Hepat* 14:736–742
38. Fadda P, La Civita L, Zignego AL et al (2002) Hepatitis C virus infection and arthritis. A clinico-serological investigation of arthritis in patients with or without cryoglobulinemic syndrome (in Italian). *Reumatismo* 54:316–323
39. Cacoub P, Saadoun D, Limal N et al (2005) Hepatitis C virus infection and mixed cryoglobulinemia vasculitis: a review of neurological complications. *AIDS* 19 Suppl 3:S128–S134
40. Alpa M, Ferrero B, Cavallo R et al (2008) Anti-neuronal antibodies in patients with HCV-related mixed cryoglobulinemia. *Autoimmun Rev* 8:56–58
41. Ammendola A, Sampaolo S, Ambrosone L et al (2005) Peripheral neuropathy in hepatitis-related mixed cryoglobulinemia: electrophysiologic follow-up study. *Muscle Nerve* 31:382–385
42. Ferri C, Mascia MT (2006) Cryoglobulinemic vasculitis. *Curr Opin Rheumatol* 18:54–63
43. Authier FJ, Bassez G, Payan C et al (2003) Detection of genomic viral RNA in nerve and muscle of patients with HCV neuropathy. *Neurology* 60:808–812
44. Authier FJ, Pawlowsky JM, Viard JP et al (1993) High incidence of hepatitis C virus infection in patients with cryoglobulinemic neuropathy. *Ann Neurol* 34:749–750
45. Lidove O, Cacoub P, Hausfater P et al (1999) Cryoglobulinemia and hepatitis c: worsening of peripheral neuropathy after interferon alpha treatment (in French). *Gastroenterol Clin Biol* 23:403–406
46. Casato M, Saadoun D, Marchetti A et al (2005) Central nervous system involvement in hepatitis C virus cryoglobulinemia vasculitis: a multicenter case-control study using magnetic resonance imaging and neuropsychological tests. *J Rheumatol* 32:484–488
47. Tembl JI, Ferrer JM, Sevilla MT et al (1999) Neurologic complications associated with hepatitis C virus infection. *Neurology* 53:861–864
48. Kayali Z, Buckwold VE, Zimmerman B et al (2002) Hepatitis C, cryoglobulinemia, and cirrhosis: a meta-analysis. *Hepatology* 36:978–985
49. Ferri C, Bertozzi MA, Zignego AL (2002) Erectile dysfunction and hepatitis C virus infection. *JAMA* 288:698–699
50. Kraus MR, Schafer A, Bentink T et al (2005) Sexual dysfunction in males with chronic hepatitis C and antiviral therapy: interferon-induced functional androgen deficiency or depression? *J Endocrinol* 185:345–352
51. Witte L, Rupp J, Heyer P et al (2008) Fibrosing alveolitis with hepatitis C-related cryoglobulinemia (in German). *Dtsch Med Wochenschr* 133:709–712
52. Kaplanski G, Maisonobe T, Marin V et al (2005) Vascular cell adhesion molecule-1 (VCAM-1) plays a central role in the pathogenesis of severe forms of vasculitis due to hepatitis C-associated mixed cryoglobulinemia. *J Hepatol* 42:334–340
53. Ferri C, Giuggioli D, Cazzato M et al (2003) HCV-related cryoglobulinemic vasculitis: an update on its etiopathogenesis and therapeutic strategies. *Clin Exp Rheumatol* 21:S78–S84
54. Ferri C, Zignego AL, Pileri SA (2002) Cryoglobulins. *J Clin Pathol* 55:4–13
55. Vitali C, Ferri C, Nasti P et al (1994) Hypercomplementaemia as a marker of the evolution from benign to malignant B cell proliferation in patients with type II mixed cryoglobulinaemia. *Br J Rheumatol* 33:791–792
56. Mazzaro C, Zorat F, Comar C et al (2003) Interferon plus ribavirin in patients with hepatitis C virus positive mixed cryoglobulinemia resistant to interferon. *J Rheumatol* 30:1775–1781
57. Zuckerman E, Keren D, Slobodin G et al (2000) Treatment of refractory, symptomatic, hepatitis C virus related mixed cryoglobulinemia with ribavirin and interferon-alpha. *J Rheumatol* 27:2172–2178
58. Cacoub P, Lidove O, Maisonobe T et al (2002) Interferon-alpha and ribavirin treatment in patients with hepatitis C virus-related systemic vasculitis. *Arthritis Rheum* 46:3317–3326
59. Giannini C, Giannelli F, Zignego AL (2006) Association between mixed cryoglobulinemia, translocation (14;18), and persistence of occult HCV lymphoid infection after treatment. *Hepatology* 43:1166–1167
60. Sansonno D, De Re V, Lauletta G et al (2003) Monoclonal antibody treatment of mixed cryoglobulinemia resistant to interferon alpha with an anti-CD20. *Blood* 101:3818–3826
61. Zaja F, De Vita S, Mazzaro C et al (2003) Efficacy and safety of rituximab in type II mixed cryoglobulinemia. *Blood* 101:3827–3834
62. Rasul I, Shepherd FA, Kamel-Reid S et al (1999) Detection of occult low-grade B-cell non-Hodgkin's lymphoma in patients with chronic hepatitis C infection and mixed cryoglobulinemia. *Hepatology* 29:543–547
63. Pozzato G, Mazzaro C, Crovatto M et al (1994) Low-grade malignant lymphoma, hepatitis C virus infection, and mixed cryoglobulinemia. *Blood* 84:3047–3053
64. Luppi M, Longo G, Ferrari MG et al (1998) Clinico-pathological characterization of hepatitis C virus-related B-cell non-Hodgkin's lymphomas without symptomatic cryoglobulinemia. *Ann Oncol* 9:495–498
65. Mazzaro C, Tirelli U, Pozzato G (2005) Hepatitis C virus and non-Hodgkin's lymphoma 10 years later. *Dig Liver Dis* 37:219–226
66. Weng WK, Levy S (2003) Hepatitis C virus (HCV) and lymphomagenesis. *Leuk Lymphoma* 44:1113–1120
67. Monti G, Pioltelli P, Saccardo F et al (2005) Incidence and characteristics of non-Hodgkin lymphomas in a multicenter case file of patients with hepatitis C virus-related symptomatic mixed cryoglobulinemias. *Arch Intern Med* 165:101–105
68. Zuckerman E, Zuckerman T (2002) Hepatitis C and B-cell lymphoma: the hemato-hepatologist linkage. *Blood Rev* 16:119–125
69. De Vita S, Sacco C, Sansonno D et al (1997) Characterization of overt B-cell lymphomas in patients with hepatitis C virus infection. *Blood* 90:776–782
70. Hermine O, Lefrere F, Bronowicki JP et al (2002) Regression of splenic lymphoma with villous lymphocytes after treatment of hepatitis C virus infection. *N Engl J Med* 347:89–94
71. Vallisa D, Bernuzzi P, Arcaini L et al (2005) Role of anti-hepatitis C virus (HCV) treatment in HCV-related, low-grade, B-cell, non-Hodgkin's lymphoma: a multicenter Italian experience. *J Clin Oncol* 23:468–473
72. Gisbert JP, Garcia-Buey L, Pajares JM et al (2005) Systematic review: regression of lymphoproliferative disorders after treatment for hepatitis C infection. *Aliment Pharmacol Ther* 21:653–662
73. Hainsworth JD, Litchy S, Burris HA III et al (2002) Rituximab as first-line and maintenance therapy for patients with indolent non-Hodgkin's lymphoma. *J Clin Oncol* 20:4261–4267
74. Gatselis NK, Georgiadou SP, Koukoulis GK et al (2006) Clinical significance of organ- and non-organ-specific autoantibodies on the response to anti-viral treatment of patients with chronic hepatitis C. *Aliment Pharmacol Ther* 24:1563–1573

75. Ramos-Casals M, Munoz S, Medina F et al (2009) Systemic autoimmune diseases in patients with hepatitis C virus infection: characterization of 1020 cases (the HISPAMEC Registry). *J Rheumatol* 36:1442–1448
76. Hsieh MY, Dai CY, Lee LP et al (2008) Antinuclear antibody is associated with a more advanced fibrosis and lower RNA levels of hepatitis C virus in patients with chronic hepatitis C. *J Clin Pathol* 61:333–337
77. Stroffolini T, Colloredo G, Gaeta GB et al (2004) Does an 'autoimmune' profile affect the clinical profile of chronic hepatitis C? An Italian multicentre survey. *J Viral Hepat* 11:257–262
78. Antonelli A, Ferri C, Pampana A et al (2004) Thyroid disorders in chronic hepatitis C. *Am J Med* 117:10–13
79. Prummel MF, Laurberg P (2003) Interferon-alpha and autoimmune thyroid disease. *Thyroid* 13:547–551
80. Zein NN, Abdulkarim AS, Wiesner RH et al (2000) Prevalence of diabetes mellitus in patients with end-stage liver cirrhosis due to hepatitis C, alcohol, or cholestatic disease. *J Hepatol* 32:209–217
81. Caronia S, Taylor K, Pagliaro L et al (1999) Further evidence for an association between non-insulin-dependent diabetes mellitus and chronic hepatitis C virus infection. *Hepatology* 30:1059–1063
82. Serfaty L, Capeau J (2009) Hepatitis C, insulin resistance and diabetes: clinical and pathogenic data. *Liver Int* 29 Suppl 2:13–25
83. Fabris P, Betterle C, Greggio NA et al (1998) Insulin-dependent diabetes mellitus during alpha-interferon therapy for chronic viral hepatitis. *J Hepatol* 28:514–517
84. Lonardo A, Adinolfi LE, Petta S et al (2009) Hepatitis C and diabetes: the inevitable coincidence? *Expert Rev Anti Infect Ther* 7:293–308
85. Tahrani A, Bowler L, Singh P et al (2006) Resolution of diabetes in type 2 diabetic patient treated with IFN-alpha and ribavirin for hepatitis C. *Eur J Gastroenterol Hepatol* 18:291–293
86. Doutre MS (1999) Hepatitis C virus-related skin diseases. *Arch Dermatol* 135:1401–1403
87. Gisbert JP, Garcia-Buey L, Pajares JM et al (2003) Prevalence of hepatitis C virus infection in porphyria cutanea tarda: systematic review and meta-analysis. *J Hepatol* 39:620–627
88. Hadziyannis SJ (1998) Skin diseases associated with hepatitis C virus infection. *J Eur Acad Dermatol Venereol* 10:12–21
89. Berk DR, Mallory SB, Keeffe EB et al (2007) Dermatologic disorders associated with chronic hepatitis C: effect of interferon therapy. *Clin Gastroenterol Hepatol* 5:142–151
90. Shengyuan L, Songpo Y, Wen W et al (2009) Hepatitis C virus and lichen planus: a reciprocal association determined by a meta-analysis. *Arch Dermatol* 145:1040–1047
91. Maticic M (2007) Lichen planus in hepatitis C virus infection: an early marker that may save lives. *Acta Dermatovenerol Alp Panonica Adriat* 16:3–6
92. Carrozzo M (2008) Oral diseases associated with hepatitis C virus infection. Part 2: lichen planus and other diseases. *Oral Dis* 14:217–228
93. Grossmann SM, Teixeira R, de Aguiar MC et al (2008) Exacerbation of oral lichen planus lesions during treatment of chronic hepatitis C with pegylated interferon and ribavirin. *Eur J Gastroenterol Hepatol* 20:702–706
94. Sanchez MJ, Bergasa NV (2008) Hepatitis C associated cardiomyopathy: potential pathogenic mechanisms and clinical implications. *Med Sci Monit* 14:RA55–RA63
95. Matsumori A (2006) Role of hepatitis C virus in cardiomyopathies. *Ernst Schering Res Found Workshop* (55):99–120
96. Ohta K, Ueda T, Nagai S et al (1993) Pathogenesis of idiopathic pulmonary fibrosis – is hepatitis C virus involved? (in Japanese). *Nihon Kyobu Shikkan Gakkai Zasshi* 31 Suppl:32–35
97. Kubo K, Yamaguchi S, Fujimoto K et al (1996) Bronchoalveolar lavage fluid findings in patients with chronic hepatitis C virus infection. *Thorax* 51:312–314
98. Meliconi R, Andreone P, Fasano L et al (1996) Incidence of hepatitis C virus infection in Italian patients with idiopathic pulmonary fibrosis. *Thorax* 51:315–317
99. Irving WL, Day S, Johnston ID (1993) Idiopathic pulmonary fibrosis and hepatitis C virus infection. *Am Rev Respir Dis* 148:1683–1684
100. Chen YC, Lu SN, Lin MC (2007) Interstitial pneumonitis after combination therapy with pegylated interferon alpha-2b and ribavirin for chronic hepatitis C. *Chang Gung Med J* 30:92–97
101. Arrieta JJ, Rodriguez-Inigo E, Ortiz-Movilla N et al (2001) In situ detection of hepatitis C virus RNA in salivary glands. *Am J Pathol* 158:259–264
102. Ramos-Casals M, Loustaud-Ratti V, De Vita S et al (2005) Sjogren syndrome associated with hepatitis C virus: a multicenter analysis of 137 cases. *Medicine (Baltimore)* 84:81–89
103. Pillemer SR, Smith J, Fox PC et al (2005) Outcome measures for Sjogren's syndrome, April 10–11, 2003, Bethesda, Maryland, USA. *J Rheumatol* 32:143–149
104. Haddad J, Deny P, Munz-Gotheil C et al (1992) Lymphocytic sialadenitis of Sjogren's syndrome associated with chronic hepatitis C virus liver disease. *Lancet* 339:321–323
105. Carrozzo M (2008) Oral diseases associated with hepatitis C virus infection. Part 1. Sialadenitis and salivary glands lymphoma. *Oral Dis* 14:123–130
106. Rosner I, Rozenbaum M, Toubi E et al (2004) The case for hepatitis C arthritis. *Semin Arthritis Rheum* 33:375–387
107. Sene D, Ghillani-Dalbin P, Limal N et al (2006) Anti-cyclic citrullinated peptide antibodies in hepatitis C virus associated rheumatological manifestations and Sjogren's syndrome. *Ann Rheum Dis* 65:394–397
108. Wener MH, Hutchinson K, Morishima C et al (2004) Absence of antibodies to cyclic citrullinated peptide in sera of patients with hepatitis C virus infection and cryoglobulinemia. *Arthritis Rheum* 50:2305–2308
109. Denman AM (2000) Systemic lupus erythematosus – is a viral aetiology a credible hypothesis? *J Infect* 40:229–233
110. McMurray RW, Elbourne K (1997) Hepatitis C virus infection and autoimmunity. *Semin Arthritis Rheum* 26:689–701
111. Qin CL, Yang QY, Liao YX (2002) Analysis of clinical and immunological features of patients with systemic lupus erythematosus complicated by hepatitis C virus infection. *Di Yi Jun Yi Da Xue Xue Bao* 22:939–941
112. Wilson LE, Widman D, Dikman SH et al (2002) Autoimmune disease complicating antiviral therapy for hepatitis C virus infection. *Semin Arthritis Rheum* 32:163–173
113. Rajan SK, Espina BM, Liebman HA (2005) Hepatitis C virus-related thrombocytopenia: clinical and laboratory characteristics compared with chronic immune thrombocytopenic purpura. *Br J Haematol* 129:818–824
114. Garcia-Suarez J, Burgaleta C, Hernanz N et al (2000) HCV-associated thrombocytopenia: clinical characteristics and platelet response after recombinant alpha2b-interferon therapy. *Br J Haematol* 110:98–103
115. Weksler BB (2007) Review article: the pathophysiology of thrombocytopenia in hepatitis C virus infection and chronic liver disease. *Aliment Pharmacol Ther* 26 Suppl 1:13–19
116. Srinivasan R (2001) Autoimmune hemolytic anemia in treatment-naive chronic hepatitis C infection. *J Clin Gastroenterol* 32:245–247
117. Fernandez AB (2006) An unusual case of autoimmune hemolytic anemia in treatment naive hepatitis C virus infection. *Hematology* 11:385–387

118. Ramos-Casals M, Garcia-Carrasco M, Lopez-Medrano F et al (2003) Severe autoimmune cytopenias in treatment-naïve hepatitis C virus infection: clinical description of 35 cases. *Medicine (Baltimore)* 82:87–96
119. Serna-Higuera C, Barcena-Marugan R, Sanz-de-Villalobos E (1999) Hemolytic anemia secondary to alpha-interferon treatment in a patient with chronic C hepatitis. *J Clin Gastroenterol* 28:358–359
120. Nomura H, Tanimoto H, Kajiwara E et al (2004) Factors contributing to ribavirin-induced anemia. *J Gastroenterol Hepatol* 19:1312–1317
121. Prieto J, Yuste JR, Beloqui O et al (1996) Anticardiolipin antibodies in chronic hepatitis C: implication of hepatitis C virus as the cause of the antiphospholipid syndrome. *Hepatology* 23:199–204
122. Leroy V, Arvieux J, Jacob MC et al (1998) Prevalence and significance of anticardiolipin, anti-beta2 glycoprotein I and anti-prothrombin antibodies in chronic hepatitis C. *Br J Haematol* 101:468–474
123. Harada M, Fujisawa Y, Sakisaka S et al (2000) High prevalence of anticardiolipin antibodies in hepatitis C virus infection: lack of effects on thrombocytopenia and thrombotic complications. *J Gastroenterol* 35:272–277
124. Ramos-Casals M, Cervera R, Lagrutta M et al (2004) Clinical features related to antiphospholipid syndrome in patients with chronic viral infections (hepatitis C virus/HIV infection): description of 82 cases. *Clin Infect Dis* 38:1009–1016
125. Cojocaru IM, Cojocaru M, Iacob SA (2005) High prevalence of anticardiolipin antibodies in patients with asymptomatic hepatitis C virus infection associated acute ischemic stroke. *Rom J Intern Med* 43:89–95
126. Mitchel LS, Jeffers LJ, Reddy KR et al (1993) Detection of hepatitis C virus antibody by first and second generation assays and polymerase chain reaction in patients with autoimmune chronic active hepatitis types I, II, and III. *Am J Gastroenterol* 88:1027–1034
127. Rust C, Beuers U (2008) Overlap syndromes among autoimmune liver diseases. *World J Gastroenterol* 14:3368–3373
128. Strassburg CP, Manns MP (2009) Treatment of autoimmune hepatitis. *Semin Liver Dis* 29:273–285
129. Bellary S, Schiano T, Hartman G et al (1995) Chronic hepatitis with combined features of autoimmune chronic hepatitis and chronic hepatitis C: favorable response to prednisone and azathioprine. *Ann Intern Med* 123:32–34
130. Kee KM, Wang JH, Lee CM et al (2004) Chronic hepatitis C virus infection associated with dermatomyositis and hepatocellular carcinoma. *Chang Gung Med J* 27:834–839
131. Moazami G, Auran JD, Florakis GJ et al (1995) Interferon treatment of Mooren's ulcers associated with hepatitis C. *Am J Ophthalmol* 119:365–366
132. Wang QS, Yuan J, Zhou SY et al (2008) Chronic hepatitis C virus infection is not associated with Mooren's ulcer. *Eye (Lond)* 22:697–700
133. Schwartz KM, Skinner JA (2008) Hepatitis C-associated osteosclerosis: a case report. *Skeletal Radiol* 37:679–681
134. Ramos-Casals M, Mana J, Nardi N et al (2005) Sarcoidosis in patients with chronic hepatitis C virus infection: analysis of 68 cases. *Medicine (Baltimore)* 84:69–80
135. Hurst EA, Mauro T (2005) Sarcoidosis associated with pegylated interferon alfa and ribavirin treatment for chronic hepatitis C: a case report and review of the literature. *Arch Dermatol* 141:865–868